

CASE REPORT

Open Access



Pembrolizumab-associated minimal change disease in a patient with malignant pleural mesothelioma

Angelika Bickel^{1*}, Irene Koneth², Annette Enzler-Tschudy³, Jörg Neuweiler³, Lukas Flatz⁴ and Martin Früh¹

Abstract

Background: Pembrolizumab is an anti- Programmed Death 1 (PD-1) antibody approved in melanoma, non-small cell lung cancer and investigated in malignant pleural mesothelioma.

The most frequent immunotherapy related autoimmune reactions include dermatitis, pneumonitis, colitis, hypophysitis, uveitis, hypothyroidism, hepatitis and interstitial nephritis.

Case presentation: We describe a 62-year old patient diagnosed with malignant pleural mesothelioma who experienced ten days after the second dose of third line therapy with pembrolizumab sudden onset of generalized edema including legs and eyelids and weight gain of 15 kg resulting from nephrotic syndrome and acute renal failure. Pembrolizumab was discontinued and prednisone, diuretics and angiotensin II receptor blocker were initiated with full recovery of symptoms and renal function. Pembrolizumab-associated minimal change disease (MCD) was confirmed by electron microscopy in the renal biopsy.

Conclusion: We are the first to describe pembrolizumab-related minimal change disease (MCD). Physicians should be aware of this side effect in patients presenting with edema and weight gain and initiate prompt renal function testing, serum albumin and urinalysis followed by steroid treatment if pembrolizumab-related MCD is suspected.

Keywords: Malignant Pleural Mesothelioma, PD-1 antibody, Pembrolizumab, Immunotherapy, Minimal change disease

Abbreviations: MCD, Minimal change disease; PD-1, Programmed death 1

Case presentation

A 62-year old patient was diagnosed with malignant biphasic pleural mesothelioma in June 2014. He experienced progressive disease after six cycles of carboplatin/pemetrexed and six cycles of second line vinorelbine. Ten days after the second dose of 200 mg of a third line therapy with pembrolizumab sudden onset of generalized edema including the legs and eyelids with weight gain of 15 kg occurred. Nephrotic syndrome with proteinuria of 19 g per day, hypoalbuminemia (15 g/l) and hypercholesterolemia of 7.8 mmol/l was diagnosed followed by acute renal failure with a rapid deterioration

of the estimated glomerular filtration rate from > 90 to 28 ml/min/1.73 m². Pembrolizumab was discontinued due to suspected immune-related renal toxicity and prednisone (1 mg/kg/ day), diuretics and an angiotensin II receptor blocker was initiated. A renal biopsy showed diffuse fusions of the epithelial foot processes on electron microscopy compatible with minimal change disease (MCD) (Fig. 1). Direct immunofluorescence microscopy was negative with no complement or immunoglobulin deposits. Within 5 weeks, creatinine values normalized and the proteinuria resolved. The patient reported on symptomatic relief of disease-associated chest pain and currently remains in stable condition without systemic therapy 10 weeks later.

* Correspondence: angelika.bickel@kssg.ch

¹Department of Oncology and Haematology, Cantonal Hospital St. Gallen, Rorschacherstrasse 95, 9007 St. Gallen, Switzerland

Full list of author information is available at the end of the article



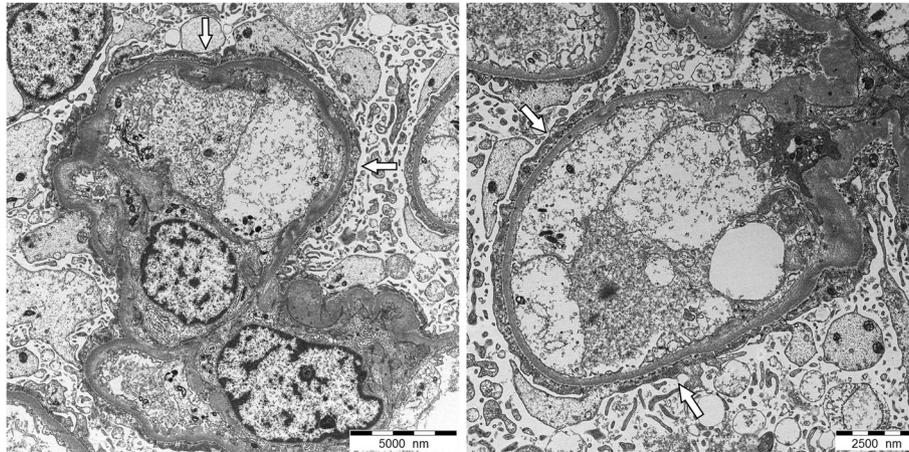

Fig. 1 Electron microscopy. Glomerular capillary loops with findings of minimal change disease: Podocytes with extensive, diffuse foot process effacement (with arrows) and microvillous transformation. No electron-dense deposits. Normal thickness of glomerular basement membrane. Uranyl acetate and lead citrate

Background and Conclusion

Pembrolizumab is an anti- Programmed Death 1 (PD-1) antibody approved for advanced melanoma that progressed following ipilimumab and, if BRAF[V600] mutant, a BRAF inhibitor and for PD-L (ligand) 1 positive advanced non-small cell lung cancer after progression to standard platinum based firstline treatment. It is investigated in multiple cancers including malignant pleural mesothelioma. Preliminary results of a single arm trial with 25 pretreated PD-L1- positive mesothelioma patients demonstrated an encouraging response rate of 28 %, a disease control rate of 76 % including durable response rates and a progression free survival rate at 6 months of 49 % [1]. Pembrolizumab disrupts the engagement of PD-1 with its ligands and impedes inhibitory signals leading to recognition of tumor cells by cytotoxic T cells. Immune related-adverse events such as dermatitis, hypophysitis, colitis and hepatitis have been reported for this class of agents. Whereas interstitial nephritis is a rare, but a well-recognised serious renal side effect, MCD has not been described in this context. Early trials with pembrolizumab have reported grade 3 and 4 edema in two patients [2] without further specification of the underlying cause. In our patient, clinical signs of nephrotic syndrome with hypovolemic acute renal failure and histologic findings on electron microscopy confirmed the diagnosis. MCD mainly occurs in conditions with activated adaptive immune system such as in young children, hematologic malignancies and autoimmune diseases. The pathology of MCD is poorly understood. Alterations of regulatory T-cells or their differentiation, epigenetic mechanisms and up-regulated secretion of proteins by podocytes may play an etiologic role. Typically, no specific changes are notable on light microscopy (ie the term “minimal change”), electron microscopy almost always shows loss of podocytes or at least a change of podocyte architecture.

MCD has also recently been described in a patient receiving ipilimumab and in mesothelioma patients in the absence of immunotherapy [3, 4]. Whether a structural and functional similarity of podocytes and mesothelial cells increases the risk of MCD with immunotherapy in this particular patient population would have to be further investigated.

To the best of our knowledge, this is the first case of a pembrolizumab- associated MCD resulting in nephrotic syndrome and acute renal failure.

Acknowledgments

Not applicable.

Funding

Not applicable.

Availability of data and materials

The datas analysed during the current case report available from the corresponding author on request.

Authors' contributions

AB, IK, LF and MF wrote the paper. AET and JN were the histopathologists and contributed to the histopathological details of the manuscript. All authors read and approved the final manuscript.

Competing interests

The authors declare that they have no competing interests.

Consent for publication

Informed consent was obtained from the patient for publication of this case report and any accompanying images. A copy of the written consent is available for review by the editor of this journal.

Ethics approval and consent to participate

Not applicable.

Author details

¹Department of Oncology and Haematology, Cantonal Hospital St. Gallen, Rorschacherstrasse 95, 9007 St. Gallen, Switzerland. ²Division of Nephrology and Transplantation Medicine, Cantonal Hospital St.Gallen, St. Gallen, Switzerland. ³Institute of Pathology, Cantonal Hospital St. Gallen, St. Gallen, Switzerland. ⁴Department of Dermatology, Cantonal Hospital St. Gallen, St. Gallen, Switzerland.

Received: 28 April 2016 Accepted: 14 August 2016

Published online: 19 August 2016

References

1. Alley EW, Schellens JHM, Santoro A, et al. Single-agent pembrolizumab for patients with malignant pleural mesothelioma (MPM). *J Thor Oncol.* 2015;10(suppl2), ORAL11.03.
2. Ribas A, Puzanov I, Dummer R, et al. Pembrolizumab versus investigator-choice chemotherapy for ipilimumab-refractory melanoma (KEYNOTE-002): a randomised, controlled, phase 2 trial. *Lancet Oncol.* 2015;16:908–18.
3. Kidd JM, Gizaw AB. Ipilimumab-associated minimal-change disease. *Kidney Int.* 2016;89(3):720.
4. Schroeter NJ, Rushing DA, Parker JP, Baltos E. Minimal-change nephrotic syndrome associated with malignant mesothelioma. *Arch Intern Med.* 1986;146(9):1834–6.

Submit your next manuscript to BioMed Central and we will help you at every step:

- We accept pre-submission inquiries
- Our selector tool helps you to find the most relevant journal
- We provide round the clock customer support
- Convenient online submission
- Thorough peer review
- Inclusion in PubMed and all major indexing services
- Maximum visibility for your research

Submit your manuscript at
www.biomedcentral.com/submit

