CASE REPORT



Open Access

Blood transcript analysis and metastatic recurrent small bowel carcinoid management

Irvin M Modlin^{1*}, Ignat Drozdov², Lisa Bodei³ and Mark Kidd⁴

Abstract

Background: Detection of neuroendocrine tumor (NET) disease progression is a key issue in determining management. Currently, assessment is by imaging (MRI/CT and Octreoscan®) and plasma Chromogranin A (CgA) measurement.

Case presentation: We report use of a NET-specific multigene PCR-derived blood transcript signature (NET Index) to assess disease and correlated CgA and gene transcripts with MRI, CT, Octreoscan[®], ¹¹C-5HTP-PET/CT and ⁶⁸Ga-DOTA-PET/CT in a patient with NET.

Conclusions: Our results identify limitations in evaluating disease status by CgA and identify that a PCR-based test is more sensitive. Alteration in NET blood gene transcript levels prior to image-based tumor confirmation suggests this parameter may also have utility as an index of therapeutic efficacy.

Keywords: Biomarker, Blood, Carcinoid, Chromogranin A, ⁶⁸Gallium, Gene marker, Neuroendocrine tumor, PCR, PET/CT

Background

NET disease is increasing in incidence and prevalence as attested to by national and internationally derived epidemiological data [1]. As a consequence of the increasing awareness of the disease and the introduction of novel efficacious therapeutic strategies (Everolimus, Sunitinib, Peptide Radio Receptor Therapy, surgical and radiofrequency ablative hepatic metastatic techniques), the clinical relevance of accurately determining the status of disease has become an issue of paramount importance. Although early diagnosis of NET disease remains a key challenge, a further critical emerging management issue is the limited ability to accurately gauge disease progress by imaging or biomarker assessment [2].

Failure to identify disease progress early and adjust therapy and the inability to delineate a lack of therapeutic efficacy and expeditiously introduce an alternative therapy are both equally deleterious to optimal management strategy and hence prejudicial to outcome. Thus, a critical limitation of outcome enhancement is reflective of three issues: 1) a paucity of specific targeted therapeutic agents and the inability to preemptively identify the

* Correspondence: imodlin@optonline.net

¹Wren Laboratories, 35 NE Industrial Road, Branford, CT 06405, USA Full list of author information is available at the end of the article

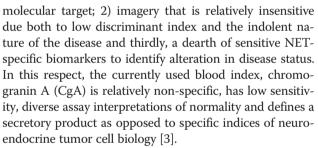

We have developed and published a blood based multigene (n = 51) transcript neuroendocrine specific index to identify NET disease status [4]. The sensitivity and specificity provide substantial information additive to current imaging techniques and plasma CgA levels in establishing alterations in disease status. This case illustrates the advantages inherent in utilizing multiple tumor-specific gene markers to identify early and specific changes in disease progression not detectable by standard imagery and biomarker analysis.

Case presentation

A fifty-five year old male with a history of hypertension, hyperlipidemia and renal calculi presented in December 2001 with flushing and mildly elevated 24 hr urinary 5-hydroxyindole acetic acid (U-5HIAA) ("carcinoid syndrome"). A small bowel neuroendocrine tumor



© 2014 Modlin et al.; licensee BioMed Central Ltd. This is an Open Access article distributed under the terms of the Creative Commons Attribution License (http://creativecommons.org/licenses/by/2.0), which permits unrestricted use, distribution, and reproduction in any medium, provided the original work is properly credited. The Creative Commons Public Domain Dedication waiver (http://creativecommons.org/publicdomain/zero/1.0/) applies to the data made available in this article, unless otherwise stated.

(NET:<2 cm) with two right lobe neuroendocrine liver metastases (NELMs) (2.8, 6.5 cm) was identified by OctreoScan[®] and MRI (CT identified one abnormality). A distal ileal resection with mesenteric lymphadenectomy, appendectomy and right lobe hepatic resection with cholecystectomy, was undertaken.

Histology (2001) indicated a Grade 2 NET, staging: T3, N2 (4/4), M1, G2, V1, R0. Ki-67 was not undertaken. His postoperative course was complicated by a right sub-diaphragmatic abscess, *Staphylococcus aureus* sepsis and was treated with antibiotics and percutaneous drainage. Annual follow-up, using CT, MRI, OctreoScan[®] and PET/CT, was instituted.

Initial progression free survival was three years. Thereafter, ¹¹C-5HTP-PET/CT detected local mesenteric recurrence and re-resection of mesenteric lymph nodes was undertaken (March 2005, September 2006). Plasma chromogranin A (CgA) and U-5HIAAs were normal. A repeat ¹¹C-5HTP-PET/CT (July 2007) identified no abnormal tracer accumulation, CgA was slightly elevated (23U/ml, upper limit of normal = 19U/ml: DAKO ELISA Kit [K0025] [5]) but U-5HIAA was normal. In April 2008, octreotide (20 mg) was empirically initiated (x1)but severe nausea and diarrhea precluded further therapy. CgA and U-5HIAA remained normal (June-July 2008). In October 2008, ¹¹C-5HTP-PET-CT identified a solitary liver metastasis at the resection margin (right lobe); both CgA and U-5HIAA were normal, circulating 51 marker gene NET Index [4] were elevated. The metastasis was successfully percutaneously cryoablated (December 2008).

In April 2009, ¹¹C-5HTP-PET/CT demonstrated five small (<1 cm) NELMs and a rib lesion (Figure 1A-B-*yellow arrows*). CgA was elevated (30U/ml) as was the NET Index (Figure 2–*time line correlating plasma CgA with NET Index and imaging/interventions*). Retreatment with octreotide (20 mg/monthly) was initiated. After 8 months, lesions were no longer visible (PET/CT December 2009). No new lesions were evident on PET/CTs, MRIs and colonoscopy. In April 2011, CgA was normal. By June 2011, serotonin was slightly raised (402, ULN = 400U/L). PET/CT in June identified no abnormalities. The NET index was abnormal during this period.

A cardiac ECHO (January 2012) identified borderline LVH, and normal appearing tricuspid valves with trace insufficiency. In February 2013, ⁶⁸Ga-DOTATOC-PET/CT identified hepatic recurrence (Figure 1C–*extent of disease*) in Segment IV, periphery of IV-V, and two lesions in Segment III (Figure 1D–*yellow arrow*). Right XII rib positivity was again noted (Figure 1E–*yellow arrow*). CgA levels were normal but the NET Index remained elevated. The patient currently exhibits stable residual NELM disease. A key management concern is the identification of progressive disease.

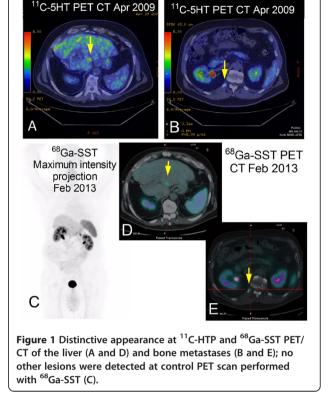

Discussion

The detection of disease progression remains a key issue in the management of well-differentiated small bowel NETs. In most centers, plasma CgA is used in conjunction with a variety of imaging. Although widely used, CgA exhibits significant limitations in terms of sensitivity and

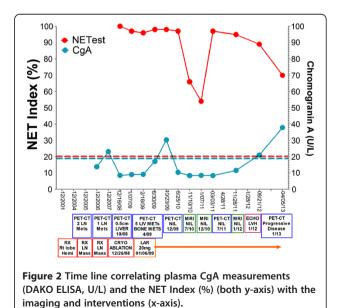

specificity and is not elevated in a substantial percentage (15-47%) of NETs [3]. Imaging, both functional and topographical, is relatively insensitive in detecting alterations in indolent disease [6] and histopathological analysis of resected specimens indicates that imagery fails to detect \sim 50% of lesions [7]. Although the introduction of ⁶⁸Ga-DOTA-PET and ⁶⁴Cu-DOTATATE has amplified the ability to detect lesions, the former is not generally available and the latter is a research technique [8]. Strategies for early detection of disease recurrence or progression that inform timely treatment initiation are therefore suboptimal [9,10].

Imaging and biomarkers

Imaging (CT, MRI, OctreoScan[®], ⁶⁸Ga-DOTA-PET/CT) are considered preeminent modalities to assess disease stability and progression of NELMs [1]. There is, however, substantial variability in efficacy. The specificity for CT is as low as 22%, while both MRI and CT are negative in up to 50% of lesions [11]. The sensitivity (69-86%) of ¹¹¹Inoctreotide scintigraphy is lower than ⁶⁸Ga-DOTA-PET/ CT (⁶⁸Ga-DOTATOC, -DOTANOC or -DOTATATE) [12] which exhibits the highest sensitivity and specificity for NELM (82-100%; 67-100%) and extra-hepatic metastasis (85-96%; 67-90%) detection. In addition, ⁶⁸Ga-DOTA-PET/CT detects lesions not identified by CT and/ or MRI in up to 67% of patients [6,13]. ¹⁸F-DOPA-PET and ¹¹C-5-HTP-PET have some utility in functionally active NETs but are not publically available. Furthermore, they are not theranostics and do not possess a therapeutic counterpart [14]. More recently, use of ⁶⁴Cu-DOTATATE may surpass ¹¹¹In and, theoretically, ⁶⁸Ga in imaging sensitivity [8]. Irrespective, it is apparent that >50% of all NELMs will be under-staged (pathological analysis of surgical specimens) [7].

The use of individual peptides as biomarkers to identify early alteration in disease status has proved of limited value (e.g., pancreatic polypeptide) or amines (e.g., serotonin) although gastrin, glucagon and insulin are useful in specific NETs [15,16]. Overall, the most widely used is CgA which broadly correlates with hepatic tumor burden and survival [17]. Elevations may be associated with tumor progression and in one report increased in 100% with progressive NELMs (disease relapse) [18]. In a retrospective analysis, a reduction of $\geq 80\%$ was predictive of complete resolution of symptoms and disease stabilization [19]. In a separate study, CgA elevation was associated with residual disease [20]. Problems with CgA include no relationship to tumor grade (which is prognostic for survival), concerns regarding sensitivity and specificity, and the absence of any universally accepted assay methodology [3,21]. The alternative, U5-HIAA, has limitations in terms of specificity and sensitivity [22,23]. Nevertheless, a reduction of U5-HIAA levels ≥80%

(or normalization) is reported as predictive of symptomatic relief, but not of disease progression [19].

Given the limitations of single agent biomarker analysis (CgA), we developed a multi-transcript (n = 51gene) molecular signature for PCR-blood analysis based on specific neuroendocrine tumor cell transcripts identified by mathematical analysis of 15 NET tissue microarrays [4]. Gene co-expression network inferences and functional enrichment analyses of tumor tissue and peripheral blood NET transcriptomes (n = 22) identified 51 candidate genes. A test set of NETs (n = 130) was used to measure gene expression by hydrolysis-based qPCR and a tumor detection classifier was built using four learning algorithms (Support Vector Machine, Linear Discrimination Analysis, K-Nearest Neighbor and Naïve Bayes). This classification algorithm was validated in two independent NET sets (n = 115, n = 120) and exhibited a high sensitivity (85-98%), and specificity (93-97%) for NET detection including gastric, pancreatic and intestinal NETs. This significantly outperformed (ROC AUC: 0.95-0.98 vs. AUC: 0.64, p < 0.0001) CgA measurements [4]. Recently, this approach has been validated in a prospectively collected patient series [24]. To quantify data we developed a classification algorithm - NET Index (0 =no disease,100 = active disease) [25]. The index identifies progressive disease with a sensitivity and specificity of 91% respectively [25]. In this case study we evaluated the utility of blood CgA levels (ELISA) and the peripheral blood hydrolysis-based qPCR of the 51 marker genes (NET Index) derived from in using imaging as a baseline comparator.

1) CgA levels

The first documented CgA measurement was made five years after initial diagnosis and was normal despite evidence of a mesenteric mass. Two years later, CgA levels remained normal despite a 0.5 cm NELM. CgA remained normal following cryoablation but became elevated after 2 months when bone and liver metastases were noted at PET-CT. Thereafter CgA levels normalized and remained within normal limits. Elevated CgA was only briefly detectable following cryotherapy when metastases were evident on imaging, but was normal when the hepatic metastatic burden was five lesions (>1 cm).

2) NET index

Circulating tumor transcripts were measured from the same samples (collected from 2008) as CgA. PCR analysis and establishment of the NET index product can be made within 8 hours of blood collection. The NET Index was elevated (95–100) from initial visit (December 2008) when residual tumor was evident by imaging (CgA was normal). After cryotherapy, CgA levels decreased (30%) but blood transcripts remained elevated and were

elevated two months prior to imaging detection of additional metastases (April 2009). The NET Index remained high despite initiation of octreotide (20 mg, January 2009) and only trended down in May and November 2010 when PET-CT identified no disease to be present. Lower levels appeared to correlate with efficacy of octreotide-therapy. Transcript levels remained low until January 2011 when progressive increases in the NET Index were noted. The highest NET Index (November 2011) was also concordant with the elevated serotonin; at this time, CgA levels were normal. The NET Index elevations preceded the ⁶⁸Ga-PET CT identification of five NELMs (February 2013). It should be noted that both a functional PET/CT with ¹¹C-5-HTP (July 2011) and an MRI (January 2012) failed to detect disease at these time points. It is likely that the five lesions noted in (2013) were too small to be detected by PET/CT and MRI (July 2011, January 2012 scans).

Conclusions

This case report describes the limitations and discrepancies in assessing NET disease status by imaging and CgA. It provides preliminary information revealing the utility of a multi-transcript gene neuroendocrine tumorselective panel.

Although CgA became transiently elevated following cryotherapy (evidence of NET destruction or surgical stress-related events), it has significant limitations for lesions ≤ 0.5 cm and can be normal despite the presence of somatostatin-avid lesions of ~1 cm [26]. Further difficulties are false positive elevations noted with concomitant proton pump inhibitor use and hypertension, cardiac disease and other endocrine pathology [3]. U-5HIAA can be falsely elevated by tryptophan-enriched foods and drugs but is elevated in ~88% of individuals with carcinoid syndrome (overall 10-15% of NETs) [22]. Twentyfour hour collection, storage and transportation render it inconvenient. The NET Index, in contrast, is not elevated by long-term PPI usage [4], cardiac disease or hypertension and was positive in all situations where imaging identified lesions (irrespective of size). Overall, the NET index was more sensitive than CgA in identifying neuroendocrine lesions and elevation was evident prior to image-based tumor confirmation in this patient. Measurement of a multi-transcript gene panel developed for gastroenteropancreatic NETs in blood provides a more sensitive and specific alternative to CgA in the diagnosis and management of NETs and with confirmation of these results in additional cases, demonstrate utility as an index of therapeutic efficacy.

Consent

Written informed consent was obtained from the patient for publication of this case report and accompanying images.

Abbreviations

5HTP: 5-hydroxytryptophan; CgA: Chromogranin A; CT: Computed tomography; DOPA: Dihydroxyphenylalanine; ECHO: Echocardiogram; GEP: Gastroenteropancreatic; MRI: Magnetic resonance imaging; NELM: Neuroendocrine liver metastasis; NET: Neuroendocrine tumor; PCR: Polymerase chain reaction; PET: Positron emission tomography; U-5HIAA: Urinary 5-hydroxyindole acetic acid.

Competing interests

The authors declare that they have no competing interests.

Authors' contributions

IMM and MK prepared the manuscript and the literature search; ID and LB reviewed and edited the manuscript; IMM, LB and MK corrected and revised the manuscript; IMM and LB treated and observed the patient; LB provided clinical images, ID and MK performed data analysis. All authors read and approved of the final manuscript.

Acknowledgements

The authors wish to thank Daniele Alaimo and Steve Callahan for technical support.

Author details

¹Wren Laboratories, 35 NE Industrial Road, Branford, CT 06405, USA. ²Bering Limited, Richmond, UK. ³Division of Nuclear Medicine, European Institute of Oncology, Milan, Italy. ⁴Department of Surgery, Yale University School of Medicine, New Haven, CT 06510, USA.

Received: 17 September 2013 Accepted: 22 July 2014 Published: 5 August 2014

References

- Modlin IM, Oberg K, Chung DC, Jensen RT, de Herder WW, Thakker RV, Caplin M, Delle Fave G, Kaltsas GA, Krenning EP, Moss SF, Nilsson O, Rindi G, Salazar R, Ruszniewski P, Sundin A: Gastroenteropancreatic neuroendocrine tumours. *Lancet Oncol* 2008, 9:61–72.
- Giandomenico V, Modlin IM, Pontén F, Nilsson M, Landegren U, Bergqvist J, Khan MS, Millar RP, Långström B, Borlak J, Eriksson B, Nielsen B, Baltzer L, Waterton JC, Ahlström H, Öberg K: Improving the diagnosis and management of neuroendocrine tumors: utilizing new advances in biomarker and molecular imaging science. *Neuroendocrinology* 2013, 28:28.
- Lawrence B, Gustafsson BJ, Kidd M, Pavel M, Svejda B, Modlin IM: The clinical relevance of chromogranin A as a biomarker for gastroenteropancreatic neuroendocrine tumors. *Endocrinol Metab Clin North Am* 2011, 40:111–134. viii. doi:10.1016/j.ecl.2010.12.001.
- Modlin I, Drozdov I, Kidd M: The Identification of gut neuroendocrine tumor disease by multiple synchronous transcript analysis in blood. PLoS One 2013, 8:e63364.
- Modlin IM, Gustafsson BJ, Drozdov I, Nadler B, Pfragner R, Kidd M: Principal component analysis, hierarchical clustering, and decision tree assessment of plasma mRNA and hormone levels as an early detection strategy for small intestinal neuroendocrine (carcinoid) tumors. *Ann Surg Oncol* 2009, 16:487–498.
- Frilling A, Sotiropoulos GC, Radtke A, Malago M, Bockisch A, Kuehl H, Li J, Broelsch CE: The impact of 68Ga-DOTATOC positron emission tomography/ computed tomography on the multimodal management of patients with neuroendocrine tumors. Ann Surg 2010, 252:850–856.
- Elias D, Lefevre JH, Duvillard P, Goéré D, Dromain C, Dumont F, Baudin E: Hepatic metastases from neuroendocrine tumors with a "thin slice" pathological examination: they are many more than you think. *Ann Surg* 2010, 251:307–310. doi:10.1097/SLA.0b013e3181bdf8cf.
- Pfeifer A, Knigge U, Mortensen J, Oturai P, Berthelsen AK, Loft A, Binderup T, Rasmussen P, Elema D, Klausen TL, Holm S, von Benzon E, Højgaard L, Kjaer A: Clinical PET of neuroendocrine tumors using 64Cu-DOTATATE: first-inhumans study. J Nucl Med 2012, 53:1207–1215. doi:10.2967/jnumed.111.101469. Epub 2012 Jul 10.
- Modlin IM, Moss SF, Chung DC, Jensen RT, Snyderwine E: Priorities for improving the management of gastroenteropancreatic neuroendocrine tumors. J Natl Cancer Inst 2008, 100:1282–1289. Epub 2008 Sep 9.

- Kulke MH, Siu LL, Tepper JE, Fisher G, Jaffe D, Haller DG, Ellis LM, Benedetti JK, Bergsland EK, Hobday TJ, Van Cutsem E, Pingpank J, Oberg K, Cohen SJ, Posner MC, Yao JC: Future directions in the treatment of neuroendocrine tumors: consensus report of the National Cancer Institute Neuroendocrine Tumor clinical trials planning meeting. J Clin Oncol 2011, 29:934–943.
- Frilling A, Akerstrom G, Falconi M, Pavel M, Ramos J, Kidd M, Modlin IM: Neuroendocrine tumor disease: an evolving landscape. Endocr Relat Cancer 2012. 19:R163–R185. doi:10.1530/ERC-12-0024. Print 2012 Oct.
- Schreiter NF, Brenner W, Nogami M, Buchert R, Huppertz A, Pape UF, Prasad V, Hamm B, Maurer MH: Cost comparison of 111In-DTPA-octreotide scintigraphy and 68Ga-DOTATOC PET/CT for staging enteropancreatic neuroendocrine tumours. *Eur J Nucl Med Mol Imaging* 2012, 39:72–82. doi:10.1007/s00259-011-1935-5. Epub 2011 Sep 17.
- Ruf J, Heuck F, Schiefer J, Denecke T, Elgeti F, Pascher A, Pavel M, Stelter L, Kropf S, Wiedenmann B, Amthauer H: Impact of Multiphase 68Ga-DOTATOC-PET/CT on therapy management in patients with neuroendocrine tumors. *Neuroendocrinology* 2010, 91:101–109. Epub 2009 Dec 9.
- Bodei L, Kidd M, Modlin I, Paganelli G: Nuclear medicine in the diagnosis and therapy of neuroendocrine tumors. In *Nuclear Oncology*. Edited by Akotlun C, Goldsmith S: Wolters Kluwer Health; 2014.
- Thomas D, Tsolakis AV, Grozinsky-Glasberg S, Fraenkel M, Alexandraki K, Sougioultzis S, Gross DJ, Kaltsas G: Long-term follow-up of a large series of patients with type 1 gastric carcinoid tumors: data from a multicenter study. Eur J Endocrinol 2013, 168:185–193. doi:10.1530/EJE-12-0836. Print 2013 Feb.
- 16. De Herder WW: Biochemistry of neuroendocrine tumours. Best Pract Res Clin Endocrinol Metab 2007, 21:33–41.
- Arnold R, Wilke A, Rinke A, Mayer C, Kann PH, Klose KJ, Scherag A, Hahmann M, Müller HH, Barth P: Plasma chromogranin A as marker for survival in patients with metastatic endocrine gastroenteropancreatic tumors. *Clin Gastroenterol Hepatol* 2008, 6:820–827. Epub 2008 Jun 10.
- Bajetta E, Ferrari L, Martinetti A, Celio L, Procopio G, Artale S, Zilembo N, Di Bartolomeo M, Seregni E, Bombardieri E: Chromogranin A, neuron specific enolase, carcinoembryonic antigen, and hydroxyindole acetic acid evaluation in patients with neuroendocrine tumors. *Cancer* 1999, 86:858–865.
- Jensen EH, Kvols L, McLoughlin JM, Lewis JM, Alvarado MD, Yeatman T, Malafa M, Shibata D: Biomarkers predict outcomes following cytoreductive surgery for hepatic metastases from functional carcinoid tumors. Ann Surg Oncol 2007, 14:780–785. Epub 2006 Dec 5.
- Sondenaa K, Sen J, Heinle F, Fjetland L, Gudlaugsson E, Syversen U: Chromogranin A, a marker of the therapeutic success of resection of neuroendocrine liver metastases: preliminary report. *World J Surg* 2004, 28:890–895.
- Marotta V, Nuzzo V, Ferrara T, Zuccoli A, Masone M, Nocerino L, Del Prete M, Marciello F, Ramundo V, Lombardi G, Vitale M, Colao A, Faggiano A: Limitations of Chromogranin A in clinical practice. *Biomarkers* 2012, 17:186–191. doi:10.3109/1354750X.2012.654511. Epub 2012 Feb 6.
- Zuetenhorst JM, Korse CM, Bonfrer JM, Peter E, Lamers CB, Taal BG: Daily cyclic changes in the urinary excretion of 5-hydroxyindoleacetic acid in patients with carcinoid tumors. *Clin Chem* 2004, 50:1634–1639. Epub 2004 Jul 9.
- Allen KR, Degg TJ, Anthoney DA, Fitzroy-Smith D: Monitoring the treatment of carcinoid disease using blood serotonin and plasma 5-hydroxyindoleacetic acid: three case examples. Ann Clin Biochem 2007, 44:300–307.
- Modlin I, Drozdov I, Alaimo D, Callahan S, Teixiera N, Bodei L, Kidd M: A multianalyte PCR blood test outperforms single analyte ELISAs for neuroendocrine tumor detection. *Endocr Relat Cancer* 2014, 21:615–28.
- Modlin I, Drozdov I, Kidd M: A multitranscript blood neuroendocrine tumor molecular signature to identify treatment efficacy and disease progress. J Clin Oncol 2013, 31(Suppl):A4137.
- Stokkel MP, Rietbergen DD, Korse CM, Taal BG: Somatostatin receptor scintigraphy and chromogranin A assay in staging and follow-up of patients with well-differentiated neuroendocrine tumors. *Nucl Med Commun* 2011, 32:731–737.

doi:10.1186/1471-2407-14-564

Cite this article as: Modlin *et al*.: Blood transcript analysis and metastatic recurrent small bowel carcinoid management. *BMC Cancer* 2014 14:564.

Submit your next manuscript to BioMed Central and take full advantage of:

- Convenient online submission
- Thorough peer review
- No space constraints or color figure charges
- Immediate publication on acceptance
- Inclusion in PubMed, CAS, Scopus and Google Scholar
- Research which is freely available for redistribution

) BioMed Central

Submit your manuscript at www.biomedcentral.com/submit