

CASE REPORT Open Access

Intraneural metastasis of gastric carcinoma leads to sciatic nerve palsy

Jiro Ichikawa¹, Seiichi Matsumoto^{1*}, Takashi Shimoji¹, Taisuke Tanizawa¹, Tabu Gokita¹, Keiko Hayakawa¹, Kaoru Aoki¹, Saori Ina¹ and Hiroaki Kanda²

Abstract

Background: Soft tissue metastases, in particular intraneural metastasis, from any carcinomas seldom occur. To our knowledge, no case of sciatic nerve palsy due to intraneural metastasis of gastric carcinoma is reported in the literature.

Case presentation: A case is reported of a 82-year old woman with sciatic nerve palsy with intraneural metastasis of gastric carcinoma. Although she had undergone partial gastrectomy with T2b, N0, M0 two years ago and primary site was cured, she developed sciatic nerve palsy from the carcinoma metastasis directly to the nerve. Operative resection and Histological examination revealed poorly differentiated adenocarcinoma, the same as her primary site adenocarcinoma.

Conclusions: Sciatica is usually caused by a herniated disc or spinal canal stenosis. Sciatic nerve palsy may be caused by nondiscogenic etiologies that may be either intrapelvic or extrapelvic. It is important to image the entire course of the nerve to distinguish these etiologies quickly. The longer the nerve compression the less likely a palsy will recover. Surgery is a good intervention that simultaneously obtains a tissue diagnosis and decompresses the nerve.

Keywords: Intraneural metastasis, Nerve palsy, Palliative surgery

Background

The common metastatic sites of gastric carcinoma are liver, lung, lymph nodes, and peritoneum whereas metastasis to soft tissue, in particular 'nerve', is extremely rare. Sciatica and Sciatic nerve palsy are usually caused by lumbar etiologies such as a herniated disc or spinal canal stenosis [1]. To our knowledge, Sciatic nerve palsy caused by intraneural metastasis of gastric carcinoma has never been described. Here we report a patient who had sciatic nerve palsy by intraneural metastasis of gastric carcinoma and was successfully treated by wide resection.

Case presentation

A 82-year-old woman was admitted to our hospital because of right sciatic nerve palsy and a mass in the right

Full list of author information is available at the end of the article



posterior thigh. Symptoms of sciatica had begun 6 months ago and then she visited another hospital and X-ray and MRI of the lumbar spine was performed. These showed slight canal stenosis of the lumbar spine. Although she was treated conservatively with medications, the symptoms worsened and sciatic nerve palsy resulted 3 weeks before visit to our hospital. Physical examination revealed a soft tissue mass of posterior thigh with pain and a drop foot with concomitant sensory loss. The patella tendon reflex was normal but Achilles tendon reflex was negative. The sensory exam and reflexes and manual muscle testing in the left leg were normal. All routine blood tests were normal. She had undergone partial gastrectomy 2 years ago. Resection was complete and TNM stage was T2b, N0, M0. The size of tumor was 8.5 x 8 cm and histological examination revealed the tumor was a poorly differentiated adenocarcinoma with no regional lymph node metastasis. She didn't receive adjuvant chemotherapy because of her age and her choice. Current Plain radiographs showed a radiolucent area in the posterior thigh without

^{*} Correspondence: smatsumoto@jfcr.or.jp

¹Department of Orthopaedic Surgery, Cancer Institute Hospital for Japanese Foundation for Cancer Research, 3-8-31 Ariake, Koto-ku, Tokyo 135-8550, Japan

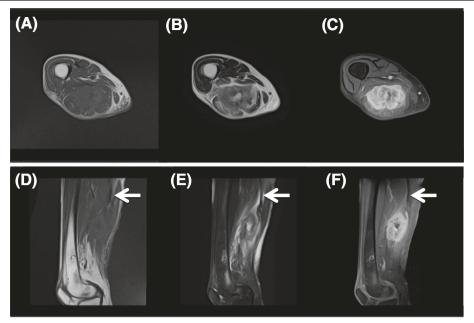

Figure 1 MRI of the thigh. Upper sections represent sagittal views, lower sections axial views. (**A**) (**D**) T1-weighted, (**B**) (**E**) T2-weighted, and (**C**) (**F**) enhanced T1-weighted images. MRI showed the mass arising from sciatic nerve (arrow) with low signal intensity on T1-weighted images, and heterogeneous high signal intensity on T2-weighted images and homogeneous high signal intensity on enhanced T1-weighted images.

calcification and no changes in the femur. MRI (Figure 1) showed the mass with low signal intensity on T1weighted images and heterogeneous high intensity on T2-weighted images and homogeneous high intensity on T1- weighted images with gadolinium enhancement was originated from sciatic nerve. We planed the surgical resection because her general condition was good and we confirmed local disease only, no evidence of another site of metastasis by CT. Surgical resection of the sciatic nerve mass was based on the assumption that the diagnosis was soft tissue sarcoma. Segmental resection of the sciatic nerve was performed because of complete paralysis and adequate margin. Intraoperative Macroscopic findings (Figure 2) revealed the sciatic nerve was tightly surrounded by the mass and the mass strongly compressed the peripheral muscles. Histological examination (Figure 3) showed poorly differentiated adenocarcinoma which was the same as her primary site adenocarcinoma and invaded the sciatic nerve. Based on these findings, we diagnosed sciatic nerve palsy due to intraneural metastasis of gastric carcinoma. She can now walk with a short leg brace and cane. She is free of recurrence in the posterior thigh without chemotherapy and radiation and remains metastasis free after 1 year follow-up.

Discussion

Hematongenous soft tissue metastases seldom occur but are seen from lung carcinoma, renal carcinoma [2,3]. Intraneural metastasis from carcinoma is extremely rare. A few cases were reported including mammary carcinoma [4], lymphoma [4], renal carcinoma [5], and melanoma [6]. To the best of our knowledge, this report is the first description of a case of sciatic nerve palsy due to intraneural metastasis of gastric carcinoma.

Soft tissue metastasis including the muscles, tendons, ligaments, subcutaneous tissues, skin and nerve is very rare compared to lungs, liver, bones and lymph nodes. Several factors have been implicated in the rarity of soft tissue metastasis such as changes in pH, accumulation of metabolites, and local temperature at soft tissue sites [7] The organs with high frequency of metastasis are

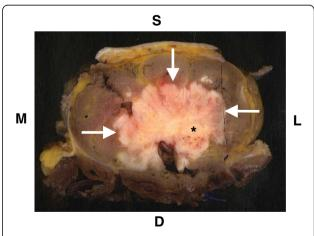

Figure 2 Macroscopic finding of axial section. The tumor (arrow) surrounded sciatic nerve (*) and compressed surrounding muscles. S; Superficial, D; Deep, M;Medial, L;Lateral.

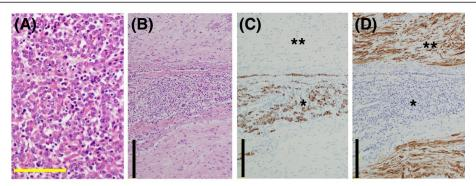

Figure 3 Histology of the stomach (A;Primary site, H&E) and thigh (B; metastatic lesion H&E). There are poorly differentiated adenocarcinoma in both lesion. Note nerve invasion of adenocarcinoma (**B**). Immunohistochemical study (**C**; Cytokeratine and **D**;S-100) clearly demonstrated nerve (* S-100 positive) invasion of poorly undifferentiated adenocarcinoma (** Cytokeratine positive).

rich in capillary vessel and have a constant flow, whereas in soft tissue blood flow is variable and is influenced by adrenergic receptors and is subject to varying tissue pressure that may affect tumor implantation [7-9]. Another reason of rarity of intraneural metastasis by carcinoma is existence of 'blood-nerve barrier' which, similar to the blood-brain barrier, may prevent implantation of tumor cells by vascular channels [10].

Sciatica is a common condition, affecting as many as 40% of adults at their lives [11] and continual sciatica can finally result in sciatic nerve palsy. Although sciatica is usually caused by lumber disc hernia and lumber canal stenosis, it is not often but we should consider the nondiscogenic sciatica, which can be categorized as either intrapelvic and extrapelvic [11]. The causes of extrapelvic include aneurysms or pseudoaneurysms of gluteal artery [12-14], tumors [15], gluteal abscess [16], avulsion fracture of the ischial tuberosity [17], and paralabral cysts [11]. There are three ways by which tumor can influence the functional and structural integrity of nerve tissue; (1) the tumor can stretch the nerve trunk by pushing it without invading the sheath; (2) the tumor can compress or strangulate the nerve by engulfing it without genuine invasion of the sheath; (3) the tumor can perforate the nerve [10,18]. Our case is consistent with (3) because MRI, Macroscopic findings, Histological examination and clinical behavior totally supported the fact that metastatic gastric carcinoma directly invaded sciatic nerve and spread the surrounding muscles. Based on these findings, we concluded the cause of sciatic nerve palsy is not the invasion of soft tissue metastasis but direct intraneural metastasis.

Treatments including radiotherapy, chemotherapy and surgical excision are controversial [2] because prognosis for patients with soft tissue metastasis is poor and mean survival was only 8.4 months [3]. This is why the management of the soft tissue metastasis including intraneural metastasis depends on the clinical setting and the

condition of the patients. In our case, although the patient was elderly, our decision for treatment was base on the below facts, 1) primary site was completely cured 2) no evidence of other site metastasis by CT 3) good general condition 4) possibility the mass could get larger and more painful in short time. Especially in the case of intraneural metastasis, surgical excision seems to be the only option [4-6] but we should be careful because of two opposite reasons 1) reductive excision means the higher rate of recurrence 2) curative excision means the larger damage and loss. Usually it is very difficult to decide which is harmless for patients, curative or reductive. In our case, we could easily emphasize the less recurrence induced by curative excision because sciatic nerve had already paralyzed. Our patient has benefitted from excision to provide the free survival but we should absolutely consider the two previous facts, 1) the success to prolong survival has been reported anecdotally after excision of solitary soft tissues masses from only renal [19] and, rarely, lung primaries [7]. 2) In addition, excision of lung and colon soft tissue metastases led to rapid local recurrence, regional lymph node spread and resulted in widespread dissemination of disease and death in short order [20-22].

Conclusions

Here we report a rare case of sciatic nerve palsy due to intraneural metastasis of gastric carcinoma with successful treatment. We carefully differentiate the causes of sciatica and sciatic nerve palsy, which are divided between discogenic and nondiscogenic including the intrapelvic and extrapelvic. Although our strategy is that we choose the excision in the case of solitary metastasis, complete cure of primary site, good condition of patients, further clinical studies are needed to investigate our strategy and to establish the standard therapy for any types of soft tissue metastasis.

Consent

Written informed consent was obtained from the patient for publication of this Case report and any accompanying images. A copy of the written consent is available for review by the Series Editor of this journal.

Abbreviations

MRI: Magnetic resonance images; CT: Computed tomography.

Competing interests

The authors declare that they have no competing interests.

Authors' contributions

Conception and design: JI Manuscript writing: JI and SM Final approval: JI, SM, HK Pathological explorations: HK Patient's management: JI, TS, TT, TG, KH, KA and SI. All authors read and approved the final manuscript.

Author details

¹Department of Orthopaedic Surgery, Cancer Institute Hospital for Japanese Foundation for Cancer Research, 3-8-31 Ariake, Koto-ku, Tokyo 135-8550, Japan. ²Department of Pathology, Cancer Institute Hospital of Japanese Foundation for Cancer Research, 3-8-31 Ariake, Koto-ku, Tokyo 135-8550, Japan.

Received: 31 March 2012 Accepted: 27 June 2012 Published: 25 July 2012

References

- Bianco AJ Jr: Low-back pain and sciatica: diagnosis and indications for treatment. J Bone Joint Surg Am 1968, 50(1):170–181.
- Damron TA, Heiner J: Distant soft tissue metastases: a series of 30 new patients and 91 cases from the literature. Ann Surg Oncol 2000, 7(7): 526–534. Review.
- Damron TA, Heiner J: Management of metastatic disease to soft tissue. Orthop Clin North Am 2000, 31(4):661–673. ix. Review.
- Meller I, Alkalay D, Mozes M, Geffen DB, Ferit T: Isolated metastases to peripheral nerves. Report of five cases involving the brachial plexus. Cancer 1995, 76(10):1829–1832.
- Varin S, Faure A, Bouc P, Maugars Y, Berthelot JM: Endoneural metastasis of the sciatic nerve disclosing the relapse of a renal carcinoma, four years after its surgical treatment. *Joint Bone Spine* 2006, 73(6):760–762.
- Cantone G, Rath SA, Richter HP: Intraneural metastasis in a peripheral nerve. Acta Neurochir (Wien) 2000, 142(6):719–720.
- Herring CL Jr, Harrelson JM, Scully SP: Metastatic carcinoma to skeletal muscle. A report of 15 patients. Clin Orthop Relat Res 1998, 355:272–281.
- Stulc JP, Petrelli NJ, Herrera L, Lopez CL, Mittelman A: Isolated metachronous metastases to soft tissues of the buttock from a colonic adenocarcinoma. Dis Colon Rectum 1985, 28(2):117–121.
- Seely S: Possible reasons for the high resistance of muscle to cancer. Med Hypotheses 1980, 6(2):133–137.
- Smith GJ, Bagnell CR, Bakewell WE, Black KA, Bouldin TW, Earnhardt TS, Hook GE, Pryzwansky KB: Application of confocal scanning laser microscopy in experimental pathology. J Electron Microsc Tech 1991, 18(1):38–49. Review.
- Jones HG, Sarasin SM, Jones SA, Mullaney P: Acetabular paralabral cyst as a rare cause of sciatica. A case report. J Bone Joint Surg Am 2009, 91(11):2696–2699.
- 12. Dudeney S, O'Farrell D, Bouchier-Hayes D, Byrne J: Extraspinal causes of sciatica. A case report. Spine (Phila Pa 1976) 1998, 23(4):494–496.
- Papadopoulos SM, McGillicuddy JE, Messina LM: Pseudoaneurysm of the inferior gluteal artery presenting as sciatic nerve compression. Neurosurgery 1989, 24(6):926–928.
- 14. Macfarlane R, Pollard SG: Iliac and gluteal artery aneurysms presenting as sciatica. *J R Soc Med* 1988, **81**(9):551–553.
- Bickels J, Kahanovitz N, Rubert CK, Henshaw RM, Moss DP, Meller I, Malawer MM: Extraspinal bone and soft-tissue tumors as a cause of sciatica. Clinical diagnosis and recommendations: analysis of 32 cases. Spine (Phila Pa 1976) 1999, 24(15):1611–1616.
- Wiesel SW, Tsourmas N, Feffer HL, Citrin CM, Patronas N: A study of computer-assisted tomography. I. The incidence of positive CAT scans in

- an asymptomatic group of patients. Spine (Phila Pa 1976) 1984, **9**(6): 549–551
- Miller A, Stedman GH, Beisaw NE, Gross PT: Sciatica caused by an avulsion fracture of the ischial tuberosity. A case report. J Bone Joint Surg Am 1987, 69(1):143–145.
- 18. Best TJ, Mackinnon SE: Intraneural vascular investigative techniques. J Reconstr Microsurg 1991, 7(3):245–248.
- Stener B, Henriksson C, Johansson S, Gunterberg B, Pettersson S: Surgical removal of bone and muscle metastases of renal cancer. Acta Orthop Scand 1984. 55(5):491–500.
- Sudo A, Ogihara Y, Shiokawa Y, Fujinami S, Sekiguchi S: Intramuscular metastasis of carcinoma. Clin Orthop Relat Res 1993, 296:213–217.
- 21. Araki K, Kobayashi M, Ogata T, Takuma K: Colorectal carcinoma metastatic to skeletal muscle. *Hepatogastroenterology* 1994, 41(5):405–408.
- Laurence AE, Murray AJ: Metastasis in skeletal muscle secondary to carcinoma of the colon–presentation of two cases. Br J Surg 1970, 57(7):529–530.

doi:10.1186/1471-2407-12-313

Cite this article as: Ichikawa et al.: Intraneural metastasis of gastric carcinoma leads to sciatic nerve palsy. BMC Cancer 2012 12:313.

Submit your next manuscript to BioMed Central and take full advantage of:

- Convenient online submission
- Thorough peer review
- No space constraints or color figure charges
- Immediate publication on acceptance
- Inclusion in PubMed, CAS, Scopus and Google Scholar
- Research which is freely available for redistribution

Submit your manuscript at www.biomedcentral.com/submit

